## **ORIGINAL RESEARCH**

# Basilar Artery Occlusion Thrombectomy Technique: An International Survey of Practice Patterns<sup>†</sup>

Piers Klein, MA; Ana Herning; Brian Drumm, MD; Jean Raymond, MD; Mohamad Abdalkader, MD; James E. Siegler, MD; Yimin Chen, MD; Xiaochuan Huo, MDPhD; Wouter J. Schonewille, MDPhD; Xinfeng Liu, MDPhD; Wei Hu, MDPhD; Xunming Ji, MDPhD; Bertrand Lapergue, MDPhD; Chuanhui Li, MD; Fana Alemseged, MDPhD; Daniel Strbian, MDPhDMSc; Urs Fischer, MDMSc; Johannes Kaesmacher, MDPhD; Hiroshi Yamagami, MDPhD; Volker Puetz, MD; Simona Sacco, MD; Espen Saxhaug Kristoffersen, MDPhD; Jelle Demeestere, MD; Kyriakos Lobotesis, MD; Dylan Roi, MD; Kubilay Aydin, MD; Francesco Diana, MD; Hesham E. Masoud, MD; Alice Ma, MBBS; Roberta Novakovic-White, MD; Fawaz Al-Mufti, MD; Yuyou Zhu, MD; Hongfei Sang, MD; Dapeng Sun, MD; Thang Huy Nguyen, MD <sup>(D)</sup>; Mai Duy Ton, MD; Jean-Christophe Gentric, MD; Jildaz Caroff, MD; Marios-Nikos Psychogios, MD; Arturo Consoli, MD; Lukas Meyer, MD; Jens Fiehler, MD; Joey English, MDPhD; Rishi Gupta, MD; Bernard Yan, MBBS; Bruce Campbell, MBBSPhD; Ashutosh P. Jadhav, MDPhD; Jin Soo Lee, MDPhD; Götz Thomalla, MD; Simon Nagel, MD; Qingwu Yang, MDPhD; Osama O. Zaidat, MDMSc; Zhongming Qiu, MDPhD; Zhongrong Miao, MDPhD; Soma Banerjee, MD; Thanh N. Nguyen, MD

**BACKGROUND:** Two recent trials demonstrated a benefit for endovascular therapy (EVT) in the treatment of basilar artery occlusion (BAO). In light of the expected increase in the use of EVT for BAO, we sought to understand the technique preferences of neurointerventionalists performing EVT for BAO.

**METHODS**: We conducted an international online survey of physician opinions on the use of EVT in BAO between January and March 2022. The survey was distributed through stroke and neurointerventional organizations. Survey questions examined selection of patients for the procedure and the techniques currently used for EVT in BAO. Responses from neurointerventionalists were analyzed.

**RESULTS:** More than 3000 participants were invited yielding 1245 respondents, of whom 543 were classified as neurointerventionalists across 52 countries and included in this analysis. Most neurointerventionalists would proceed to EVT for occlusions of the V4 segment, the basilar artery, or the posterior cerebral artery, without regard for prior intravenous thrombolysis. For BAO of embolic etiology, aspiration only thrombectomy was the preferred method of 50.3% of neurointerventionalists. For BAO of atherosclerotic disease etiology, combined stent retriever and aspiration thrombectomy was the preferred method of 40.5% of neurointerventionalists. The majority of neurointerventionalists (88.0%) would proceed to stenting after 3 or fewer

Correspondence to: Thanh N. Nguyen, MD, FSVIN, FAHA, Boston Medical Center, 1 Boston Medical Center, Boston, MA 02118.

E-mail: Thanh.Nguyen@bmc.org

Brian Drumm, MD, Imperial College Healthcare NHS Trust, Charing Cross Hospital, London W6 8RF, UK.

<sup>†</sup>This was presented at the 2022 SVIN meeting.

© 2022 The Authors. Published on behalf of the American Heart Association, Inc., and the Society of Vascular and Interventional Neurology by Wiley Periodicals LLC. This is an open access article under the terms of the Creative Commons Attribution-NonCommercial License, which permits use, distribution and reproduction in any medium, provided the original work is properly cited and is not used for commercial purposes.

Stroke: Vascular and Interventional Neurology is available at: www.ahajournals.org/journal/svin

1

E-mail: brian.drumm@nhs.net

This manuscript was sent to Dr. Andrei V. Alexandrov, Guest Editor, for review by expert referees, editorial decision, and final disposition.

failed passes for patients with BAO of intracranial atherosclerotic disease etiology. In patients undergoing stenting, aspirin and clopidogrel was the most common antiplatelet regime (52.4%).

**CONCLUSIONS:** Among the surveyed neurointerventionalists, the most common techniques for EVT of patients with BAO were contact aspiration or combined stent retriever with aspiration thrombectomy. For patients with BAO due to intracranial atherosclerotic disease, the majority of neurointerventionalists were willing to stent and do so most often after 3 or fewer failed passes and with the use of dual antiplatelet medications. Further study is needed to determine the optimal technique for EVT of BAO with or without intracranial atherosclerotic disease.

Key Words:

Key Words: basilar artery Contact aspiration intracranial angioplasty intracranial stenting ischemic stroke stent retriever thrombectomy

ndovascular therapy (EVT) has been described as a treatment for patients with basilar artery occlusion (BAO) for over 30 years,<sup>1</sup> though the indications and technique have evolved over time. Despite representing up to 10% of large vessel occlusion strokes<sup>2</sup> and having a higher mortality rate than occlusions of the anterior circulation, BAO has been comparatively understudied.<sup>3</sup> Registry data suggesting positive outcomes with EVT in BAO<sup>4–8</sup> led to the widespread use of the procedure, despite the inconclusive results of the BEST (Basilar Artery Occlusion Endovascular Intervention versus Standard Medical Treatment) and BASICS (Basilar Artery International Cooperation Study) trials.<sup>9–12</sup>

Four main techniques for EVT are used in BAO: contact aspiration only thrombectomy, stent retriever thrombectomy,<sup>13</sup> combined stent retriever and aspiration thrombectomy (combined thrombectomy), and angioplasty<sup>14</sup> with or without stenting.<sup>15</sup> The first 3 techniques are typically used as first-line during EVT while angioplasty with or without stenting is more likely used for large-vessel occlusion (LVO) related to intracranial atherosclerosis or after failure of another technique.<sup>16,17</sup> In the event that stenting is pursued, antiplatelet therapy is used both acutely and during follow-up.<sup>18</sup>

In contrast to the BEST and BASICS trials, the preliminary results of the ATTENTION (Endovascular Treatment for Acute Basilar Artery Occlusion) and BAOCHE (Basilar Artery Occlusion Chinese Endovascular) randomized controlled trials support the effectiveness of EVT for BAO.<sup>19,20</sup> In anticipation of the full results of these trials, and in light of the multiple technical approaches to BAO thrombectomy, we conducted an international survey of clinicians who perform EVT on patients with BAO. The primary objective of this study was to understand the technique preferences of neurointerventionalists performing EVT for BAO, stratified by the underlying pathophysiological mechanisms. The secondary objective of this study was to evaluate whether the technical preferences of neurointerventionalists differed by strata of country income (high- versus middle-income countries). We hypothesized that considerations of cost would lead to differences in technical preferences between strata, with greater use of stent-retriever technology in high-income countries and greater use of contact aspiration in middle-income countries.

## METHODS

The ABBA (After the BEST of BASICS) survey was a large international survey of clinician opinions toward the use of EVT for BAO.<sup>11,12</sup> Institutional review board approval was obtained from the co-lead site. Deidentified data are available upon request to the corresponding author.

#### Design

Details of the survey design have been previously published.<sup>11</sup> Briefly, 23 questions covering 6 BAO topics were created after review of the existing literature, with subsequent feedback by coauthors. An electronic version of the survey was created using the Research Electronic Data Capture system (Version 12.0.5). The estimated completion time was less than 10 minutes. Questions were designed to determine the respondent's current views and practices with regard to the use of EVT for BAO. Standard medical management was defined as any combination of antithrombotics, intravenous thrombolysis, antihypertensive, or statin medications, Advanced imaging was defined as any intracranial imaging other than a noncontrast computed tomography head and computed tomography angiography. Neurointerventionalists included interventional neurologists, interventional neuroradiologists, and endovascular neurosurgeons. Noninterventionists included stroke neurologists at either primary or thrombectomycapable centers or neuroradiologists. Questions regarding techniques used for EVT were presented to neurointerventionalists only through the use of branching logic. The survey was developed in English and additionally translated into Chinese by a nativespeaking Chinese physician (Y.C.). Translations were verified by another bilingual physician (X.H.). Complete survey questions are presented in Supplement 1.

## Distribution

The ABBA survey was conducted between January 18, 2022 and March 31, 2022. A web-based link was distributed through international stroke and neurointerventional organizations: the Dutch Neurovascular Society, the British and Irish Association of Stroke Physicians, Stroke Clinical Trials Network in Ireland, International stroke trial network of a coauthor (U.F.), the Brazil Stroke Society, the Colombia Association of Neurology, German Stroke Trial Network, the Italian Stroke Association, the Japanese Society for Neuroendovascular Therapy, the Madrid Association of Neurology, the Norway Stroke Organization, the European Stroke Organization blog, Indonesian Neurointerventionists, the Society of Vascular and Interventional Neurology (SVIN), and the Global SVIN COVID-19 stroke registry. The survey was also shared through electronic messaging app distribution to 5 organizations: 2 neurointerventional groups, the WeChat Stroke Network in China, MT2020, and Women in Neurointervention. Participants were additionally invited directly by the authors.

## **Statistical Analysis**

Statistical analysis was performed using JMP 15 software (SAS Institute, Cary, NC). Descriptive statistics are provided where appropriate. Group differences were evaluated using the chi-square test or Fisher's exact test. Statistical significance was set at  $\alpha$ =0.05.

## RESULTS

There were a total of 1245 responses collected across 73 countries. More than half of respondents were classified as noninterventionists (702, 56.4%). Three quarters of respondents and more than 85% of neurointerventionalist respondents were male. Most respondents were in practice for 10 years or fewer. The overall demographic characteristics of respondents are shown in Table 1. Differences in specialist (neurologist, stroke, neuroradiologist, and neurointerventionist) approaches to BAO selection and treatment are examined in a separate publication.<sup>21</sup> For this analysis, only the responses

## Nonstandard Abbreviations and Acronyms

ATTENTION	Endovascular Treatment for Acute Basilar Artery Occlusion
BAO	basilar artery occlusion
BAOCHE	Basilar Artery Occlusion Chinese
	Endovascular
EVT	endovascular therapy
LVO	large-vessel occlusion
mRS	modified Rankin scale
NIHSS	National Institutes of Health Stroke Scale

#### Table 1. Demographics

Characteristic Number (column %		olumn %)	
	All respondents	Interventionists	
Years of practice (y)			
0–5	337 (27.09)	157 (28.91)	
>5-10	334 (26.86)	170 (31.31)	
>10-15	260 (20.90)	111 (20.44)	
>15	313 (25.16)	105 (19.34)	
Gender			
Male	934 (75.02)	469 (86.37)	
Female	311 (24.98)	74 (13.63)	
Specialty			
Stroke neurologist			
At thrombectomy center	557 (44.74)	-	
At primary center	125 (10.04)	-	
Neuroradiologist	20 (1.61)	-	
Neurointerventionist			
Interventional neurologist	301 (24.18)	301 (55.43)	
Interventional neuroradiologist	174 (13.98)	174 (32.04)	
Endovascular neurosurgeon	68 (5.46)	68 (12.52)	
Specialty category			
Interventionist	543 (43.61)	543 (100.00)	
Noninterventionist	702 (56.39)	_	
National income level			
High income	799 (64.18)	279 (51.38)	
Middle income	446 (35.82)	264 (48.62)	

from 543 neurointerventionalists across 52 countries were analyzed. Among the neurointerventionalists, 279 (51.4%) were from high-income countries and 264 (48.6%) were from middle-income countries.

## **Patient Selection**

Nearly all neurointerventional respondents (535, 98.5%) believed that in certain circumstances EVT is superior to medical management for patients with BAO. More

than half of respondents (270, 52.4%) would perform thrombectomy on patients with an occlusive lesion at the V4 segment of the vertebral artery, and 69.1% were in favor of EVT in cases of isolated posterior cerebral artery first section (P1) occlusions. For BAO patients with a prestroke modified Rankin scale (mRS) score of  $\leq$ 3, 45.4% (235) of respondents would offer thrombectomy. For patients with a premorbid mRS score of  $\leq$ 2, 48.3% (250) of respondents would offer thrombectomy (Table 2). Neurointerventional respondents from high-income countries were more likely to offer EVT for BAO patients with higher degree of prestroke disability compared with those from middle-income countries (prestroke mRS $\leq$ 3: 50.9% versus 39.2%, prestroke mRS $\leq$ 2: 40.7% versus 56.7%; *P*=0.002).

Regardless of presenting National Institutes of Health Stroke Scale (NIHSS), 40.5% (210) of neurointerventional respondents would offer BAO thrombectomy, whereas 33.8% (175) would offer thrombectomy to patients with a NIHSS score of  $\geq$ 6 and 16.0% (83) respondents would offer thrombectomy to patients with a NIHSS score of  $\geq$ 10. For 96.1% (490) of respondents, the use of intravenous thrombolysis would not affect the decision to proceed to thrombectomy (Table 2).

## First-Line BAO Technique by Etiology

More than half of neurointerventional respondents (256, 50.3%) would use contact aspiration only as their first-line technique in the treatment of patients with presumed embolic etiology of BAO and 27.1% (138) would use combined aspiration and stent retriever thrombectomy. An additional 18.5% (94) of respondents would determine their first-line technique based on patient specific factors and 3.1% (16) of respondents would use stent-retriever-only thrombectomy (Table 2). Respondents from high-income countries were more likely to select aspiration-only thrombectomy (62.2% versus 36.8%) and less likely to select combined thrombectomy (21.1% versus 33.9%) than respondents from middle-income countries (P<0.0001, Table 3, Figure 1).

The most common first-line technique for BAO caused by intracranial atherosclerotic disease (ICAD) selected by neurointerventional respondents was combination aspiration and stent retriever thrombectomy (207, 40.5%), whereas 23.7% (121) would use aspiration-only thrombectomy. Angioplasty was selected by 16.4% (84) of respondents and 14.5% (74) of respondents selected stent-retriever-only thrombectomy. Only 2.2% (11) of respondents would select stenting as their first-line technique (Table 2). Respondents from high-income countries were more likely to select aspiration-only thrombectomy (40.1% versus 5.0%) and less likely to select combined thrombectomy

Question	n (column %)
I believe that, in certain predefined situations, additions is superior to standard medical treatment for patien occlusion	
Agree or strongly agree	535 (98.53)
Neither agree nor disagree	5 (0.92)
Disagree or strongly disagree	3 (0.55)
For basilar artery occlusion with presumed embolic of with this technique first-line	etiology, I would proceed
Aspiration only	256 (50.30)
Combined aspiration and stent retriever	138 (27.11)
Stent retriever only	16 (3.14)
I would decide based upon site of occlusion	53 (10.41)
I would decide based on thrombus surface	41 (8.06)
Other	5 (0.98)
For basilar artery occlusion with presumed ICAD, I w technique first line	vould proceed with this
Aspiration only	121 (23.68)
Combined aspiration and stent retriever	207 (40.51)
Stent retriever only	74 (14.48)
Angioplasty	84 (16.44)
Stent	11 (2.15)
Other	14 (2.74)

For basilar artery occlusion secondary to ICAD, in the event of failed

reperfusion, I would proceed to intracranial stent with or without angioplasty after this number of failed passes

1 Pass	75 (14.71)
2 Passes	128 (25.10)
3 Passes	246 (48.24)
4 Passes	33 (6.47)
Other	28 (5.49)
In cases where patients are undergoing stenting for bas which antiplatelet medication combination would you	,
Aspirin and clopidogrel	267 (52.35)
Aspirin and ticagrelor	122 (23.92)
Aspirin and prasugrel	38 (7.45)
Aspirin and glycoprotein IIb/IIIa inhibitor	198 (38.82)
Single antiplatelet agent	16 (3.14)

For an isolated P1 occlusion, I would consider proceeding to thrombectomy within my accepted time frame

Other

Strongly agree	152 (29.52)
Agree	204 (39.61)
Neither agree nor disagree	117 (22.72)
Disagree	37 (7.18)
Strongly disagree	5 (0.97)

In my opinion, with regards to stenting or angioplasty in patients with basilar artery occlusions patients who are noted to have an underlying atheromatous lesion felt to be significant

I would consider stenting or angioplasty	465 (91.00)
Stenting or angioplasty should not be considered	34 (6.65)
Thrombectomy should not be routinely performed on patients outside of a clinical trial	8 (1.57)
Other	4 (0.78)

(Continued)

36 (7.06)

#### Table 2. Continued

With regard to patients who have received IV thrombolysis with known basilar

artery occlusion	,
IVT would not influence my decision	490 (96.08)
Thrombectomy should not be routinely performed on patients who have received IVT outside of a clinical trial	7 (1.37)
Thrombectomy should not be routinely performed on patients outside of a clinical trial	7 (1.37)
Other	6 (1.18)
In my opinion, with regards to the site of posterior circu EVT, thrombectomy should be performed on occlusi	
Middle or distal basilar artery	33 (6.41)
Proximal, middle, or distal basilar artery	185 (35.92)
V4 segment of vertebral artery, proximal, middle, or distal basilar artery, or posterior cerebral artery	270 (52.43)
Thrombectomy should not be routinely performed on patients outside of a clinical trial	14 (2.72)
Other	13 (2.52)
Thrombectomy should be offered to patients with the f mRS score, within my accepted time frame, imaging stroke severity	
<u></u>	250 (48.26)
	235 (45.37)
Thrombectomy should not be routinely performed on patients outside of a clinical trial	17 (3.28)
Other	16 (3.09)
Thrombectomy should be offered to patients with the f my accepted time frame, imaging requirements, and	
≥6	175 (33.78)
≥10	83 (16.02)
<6	7 (1.35)
Regardless of NIHSS scale	210 (40.54)
Thrombectomy should not be routinely performed on patients outside of a clinical trial	9 (1.74)

EVT indicates endovascular therapy; ICAD, intracranial atherosclerotic disease; IVT, intravenous thrombolysis; mRS, modified Rankin scale; and NIHSS, National Instituted of Health Stroke Scale.

34 (6.56)

\*Multiple answers permitted.

(36.8% versus 44.8%) than respondents from middleincome countries (P<0.0001, Table 3, Figure 1).

## Angioplasty or Stenting

In the setting of a significant intracranial atherosclerotic lesion in patients with BAO, most neurointerventionalists (465, 91.0%) would consider endovascular stenting or angioplasty. Given an ICAD etiology for BAO, 14.7%, 25.1%, and 48.2% of respondents would proceed to stenting or angioplasty after 1, 2, or 3 passes, respectively, without successful reperfusion (Table 2). Compared with neurointerventional respondents from middle-income countries, respondents from high-income countries were less likely to proceed to

	· ·	fied Techniques	
Question	n (col	umn %)	P value
	Middle income	High income	
For basilar artery occlusion w with this technique first line		lic etiology, I wou	ld proceed
Aspiration only	88 (36.82)	168 (62.22)	<0.0001
Combined aspiration and stent retriever	81 (33.89)	57 (21.11)	
Stent retriever only	8 (3.35)	8 (2.96)	
I would decide based upon site of occlusion	27 (11.30)	26 (9.63)	
I would decide based on thrombus surface	35 (14.64)	6 (2.22)	
Other	0 (0.00)	5 (1.85)	
For basilar artery occlusion w (ICAD), I would proceed wi			otic disease
Aspiration only	12 (5.02)	109 (40.07)	<0.0001
Combined aspiration and stent retriever	107 (44.77)	100 (36.76)	
Otarat vatilarian and	44 (47 45)	00 (10 10)	

Combined aspiration and stent retriever	107 (44.77)	100 (36.76)	
Stent retriever only	41 (17.15)	33 (12.13)	
Angioplasty	67 (28.03)	17 (6.25)	
Stent	5 (2.09)	6 (2.21)	
Other	7 (2.93)	7 (2.57)	

For basilar artery occlusion secondary to ICAD, in the event of failed reperfusion, I would proceed to intracranial stent with or without angioplasty after this number of failed passes

1 Pass	30 (12.61)	45 (16.54)	<0.0001
2 Passes	70 (29.41)	58 (21.32)	
3 Passes	128 (53.78)	118 (43.38)	
4 Passes	9 (3.78)	24 (8.82)	
Other	1 (0.42)	27 (9.93)	

In cases where patients are undergoing stenting for basilar artery occlusions, which antiplatelet medication combination would you use\*

which antiplatelet medication combination would you use				
Aspirin and clopidogrel	169 (49.42)	98 (29.25)	<0.0001	
Aspirin and ticagrelor	60 (17.54)	62 (18.51)		
Aspirin and prasugrel	9 (2.63)	29 (8.66)		
Aspirin and glycoprotein Ilb/Illa inhibitor	92 (26.90)	106 (31.64)		
Single antiplatelet agent	6 (1.75)	10 (2.99)		
Other	6 (1.75)	30 (8.96)		

\*Multiple answers permitted.

stenting or angioplasty after 3 or fewer passes (81.2% versus 95.8%; P<0.0001, Table 3).

## **Antiplatelet Agents\***

In cases where stenting is required in patients with BAO occlusion, respondents were most likely to use dual antiplatelet therapy with aspirin and clopidogrel (267, 52.4%), followed by aspirin and a glycoprotein IIb/IIIa inhibitor (198, 38.8%), and aspirin with tica-grelor (122, 23.9%). A small proportion of respondents would select combination aspirin and prasugrel (38, 7.5%) or single antiplatelet therapy (16, 3.1%, Table 2).

Other

<sup>\*</sup>A combination of selections was allowed.

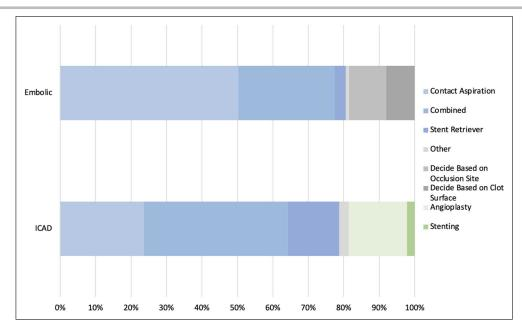

Figure 1. Choice of endovascular therapy technique by occlusion etiology.

Respondents from high-income countries were more likely to select aspirin and glycoprotein IIb/IIIa inhibitor (31.6% versus 26.9%; P<0.0001) for periprocedural management of acute stenting compared with middle-income countries. Middle-income country respondents were more likely to select aspirin and clopidogrel (71.0% versus 36.0%; P<0.0001, Table 3) compared with high-income countries respondents. Aspirin and ticagrelor were similarly next favored by middle-income and high-income country respondents (25.2% versus 22.8%) for stent management (Figure 2).

## DISCUSSION

In this large international survey, most neurointerventionalists were supportive of the statement that EVT is superior to medical management for BAO, would perform EVT for occlusions between the V4 segment of the vertebral artery and the P1 segment of posterior cerebral artery, and would perform EVT without regard to prior intravenous thrombolysis therapy. In the case of embolic lesions, neurointerventionalists were more likely to use contact aspiration-only thrombectomy as their first-line technique, whereas in the case of intracranial atherosclerotic lesions, neurointerventionalists were most likely to use combined stent retriever and aspiration thrombectomy as their first-line technique. Neurointerventionalists would readily proceed to angioplasty or stenting with dual antiplatelet therapy in the setting of persistent occlusion by an atherosclerotic lesion.

Before May 2022, no randomized controlled trial had demonstrated the benefit of EVT in the treatment of

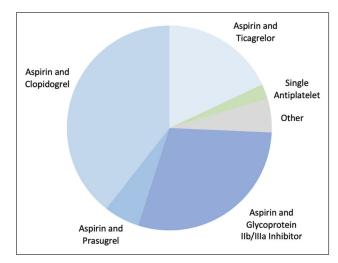

Figure 2. Choice of antiplatelet regimen during acute stenting for basilar occlusion.

BAO, though registry data supported its use. The preliminary results of 2 trials presented at the European Stroke Organization Conference 2022, ATTENTION and BAOCHE, indicate that EVT is superior to medical management for selected BAO.<sup>19,20</sup> The ATTEN-TION trial included patients with confirmed occlusion of the basilar artery, a baseline NIHSS score  $\geq$  10, and a premorbid mRS  $\leq$  2 within 12 hours of symptom onset. The BAOCHE trial included patients with confirmed occlusion of the basilar artery or bilateral vertebral arteries, a baseline NIHSS score  $\geq$  6, and a premorbid mRS  $\leq$  1 within 6–24 hours from symptom onset. The ATTENTION trial permitted the use of any EVT technique at the discretion of the treating physician. The BAOCHE trial required the use of the Solitaire FR device for the first pass as part of stent-retriever-only or combined thrombectomy and permitted angioplasty or stenting after one pass with persistent occlusion due to ICAD.<sup>19,20</sup>

In this survey, conducted before the release of results from the ATTENTION and BAOCHE trials, a majority (98.5%) of neurointerventionalists surveyed believed that EVT was superior to medical management for BAO in certain circumstances. There was consensus for patient selection factors among respondents. In a patient with a premorbid mRS<2, 93.6% of neurointerventionalists would proceed to EVT. There were 90.3% of neurointerventionalists who would proceed to EVT in a patient with NIHSS score>10 and 40.5% would proceed regardless of NIHSS score. Responses from 88.4% of neurointerventionalists indicated that they would proceed to EVT in a patient with an occlusion of any segment of the basilar artery, and 52.4% would additionally proceed to EVT with an occlusion of the V4 segment of the vertebral artery or of the P1 segment of the posterior cerebral artery.<sup>22,23</sup> The opinions of neurointerventionalists in this survey align closely with the inclusion criteria of the ATTENTION trial, suggesting the results of this trial may align with current clinical practice. Neurointerventionalists in this survey were permissive of treating patients with increased premorbid status.

The ASTER (Contact Aspiration versus Stent Retriever for Successful Revascularization). ASTER2 (Contact Aspiration versus Stent Retriever for Successful Revascularization), and COMPASS (Cardiovascular Outcomes for People Using Anticoagulation Strategies) randomized clinical trials demonstrated no difference in the rate of recanalization between firstline technique with stent-retriever-only compared to either contact aspiration-only<sup>24</sup> or combined thrombectomy in the treatment of anterior circulation LVO.<sup>25,26</sup> Prior registry-based studies of LVO of the posterior circulation suggested that combined thrombectomy was superior to both aspiration-only thrombectomy and stent-retriever-only thrombectomy. Furthermore, they found that aspiration-only thrombectomy was superior to stent-retriever-only thrombectomy.<sup>27,28</sup> In accordance with these findings, surveyed neurointerventionalists more often reported using combined thrombectomy or aspiration-only thrombectomy rather than stent-retriever-only thrombectomy as their first-line technique. As most of the anterior circulation LVO trials, the BEST and BAOCHE trials used stent retriever as first-line technique, 10,17,20 it is intriguing that other techniques are now commonplace in EVT for BAO.

The ability to distinguish BAO related to embolic as compared to ICAD etiology can be challenging. Asian or African American demographic, smoking history, prior images indicating intracranial stenosis, presence of vessel calcification on computed tomography, midbasilar occlusion, and higher clot perviousness<sup>29</sup> would be suggestive of ICAD whereas history of atrial fibrillation and distal BAO may preferentially suggest an embolic mechanism.<sup>30</sup> In the setting of BAO with presumed embolic etiology, more than half (50.3%) of neurointerventionalists surveyed would select aspirationonly thrombectomy as their first-line technique with the next most frequent technique being combined stent-retriever and aspiration thrombectomy (27.1%).

In the setting of BAO believed to be due to ICAD, there was greater preference for the use of combined stent-retriever and aspiration thrombectomy (40.5% of respondents) with the next most frequent technique being aspiration-only thrombectomy (23.7%). This differential is in line with several studies reporting that stent retriever as first-line approach to debulk thrombus for ICAD-related LVO may lead to higher rates of successful reperfusion, lower rates of rescue treatment, and iatrogenic dissection as compared with contact aspiration.<sup>31,32</sup> Moreover, removal of the thrombus within ICAD-related LVO may be challenging because of lack of contact between the catheter tip and thrombus with contact aspiration.<sup>33</sup> In patients undergoing percutaneous intervention for ST-segment-elevation myocardial infarction, aspiration thrombectomy has not been demonstrated to improve clinical outcomes in a metaanalysis of 3 randomized trials,<sup>34</sup> and the benefit of primary aspiration for ICAD-related LVO remains to be validated.31

Differences in respondent preferences by country income were observed for all techniques. Respondents from middle-income countries, with most originating from China in these strata, were more likely to use combined thrombectomy and less likely to use aspirationonly thrombectomy compared with respondents from high-income countries, regardless of the etiology of the BAO. This differential may be reflective of the higher rates of ICAD-related LVO in the Asian population<sup>35</sup> and the potential for higher reperfusion with first-line stentretriever technique compared with contact aspiration in patients with underlying ICAD-related occlusion.<sup>32</sup> It is also possible that the significantly higher cost of stentretriever technology in high-income countries such as the United States compared with middle-income countries may affect preferential decision making toward greater use of contact aspiration.<sup>36</sup>

Treatment failure is a significant concern for all EVT methods with failure to achieve recanalization observed in approximately 10%–15% of BAO patients.<sup>16,37</sup> Similar to anterior LVO stroke, the first-pass effect<sup>38,39</sup> is observed in BAO occlusion<sup>40</sup> with the odds of failed recanalization and subsequent poor neurological outcome increasing for every additional pass. The

benefits of EVT in BAO may be attenuated when more than 3 passes are required for recanalization.<sup>37</sup> Angioplasty with or without stenting has been demonstrated to prevent unsuccessful EVT in patients after the failure of another technique.<sup>41,42</sup> In 1 retrospective study of patients who underwent EVT for BAO, angioplasty prevented treatment failure in 65 of 188 successfully reperfused patients.<sup>16</sup> Most neurointerventionalists (91.0%) surveyed were willing to proceed to angioplasty or stenting in the case of persistent occlusion due to ICAD. Furthermore, most (88.1%) were willing to do so after 3 or fewer passes.

When performing stenting in the setting of persistent occlusion due to ICAD, most neurointerventionalists (92.3%) chose to use dual antiplatelet therapy. The most common dual antiplatelet therapy choices were aspirin and clopidogrel or aspirin and a glycoprotein Ilb/Illa inhibitor, but no combination had the support of more than 40% of those surveyed. Only 5.6% of interventionists would select aspirin and prasugrel therapy, perhaps reflecting concern over bleeding risk with prasugrel. The heterogeneity of practice seen in this survey is in keeping with prior surveys of antithrombotic use in acute intracranial stenting and a lack of widely accepted evidence-based guidelines to inform practice.<sup>18,43</sup> Cost may also play a role in the selection of an antiplatelet regimen given the large differences in medication cost between agents.

Although this survey captured the opinions of a large number of neurointerventionalists from many countries across the globe, the results should be interpreted with caution. As with all surveys, the results of this study reflect only current clinical practice and cannot be used to determine the optimal clinical treatment or endovascular technique for patients with BAO. Additionally, there is the potential risk of reporting bias as the responses were self-reported. It is possible that a respondent who indicated a given technique or medication as their first-line option uses a different technique or medication in the majority of treated patients. Survey recruitment was primarily conducted through national and international organizations; as a result, the participants may not reflect all neurointerventionalists but rather only those who are actively involved in such organizations. Although half of the neurointerventionalists in the survey were from middle-income countries, there were no participants from low-income countries. This may reflect both the lack of endovascular resources in these countries<sup>44,45</sup> and a sampling bias.

## CONCLUSIONS

In this large international survey of current practices about EVT for BAO, the majority of surveyed neurointerventionalists supported the belief that EVT was superior to medical management, were willing to proceed to EVT for occlusions of any segment of the basilar, proximal posterior cerebral, and distal vertebral artery, and preferred to use aspiration-only thrombectomy or combined thrombectomy as first-line technique. For patients with BAO due to ICAD, neurointerventionalists were willing to proceed to stenting and to do so most often after <3 failed passes. There was no consensus on the choice of antiplatelet therapy following stenting. Further study is needed to understand the optimal technique for EVT of BAO with or without underlying ICAD, the optimal antiplatelet regimen in the setting of acute stenting, the motivations of neurointerventionalists for selecting a specific technique, and to determine if practice patterns change as the use of EVT becomes more widespread in the future.

#### **ARTICLE INFORMATION**

Received August 7, 2022; Accepted September 30, 2022

#### Affiliations

Department of Radiology, Boston Medical Center, Boston University Chobanian and Avedisian School of Medicine, MA (P.K., A.H., M.A., T.N.N.); Department of Neurology, Boston Medical Center, Boston University Chobanian and Avedisian School of Medicine, MA (P.K., A.H., T.N.N.): Department of Stroke Medicine, Imperial College Healthcare NHS Trust, Charing Cross Hospital, London, UK (B.D., S.B.); Department of Radiology, Interventional Neuroradiology Division, Centre Hospitalier de l'Universite de Montreal, Quebec, Canada (J.R.); Cooper Neurological Institute, Cooper University Hospital, Camden, NJ (J.E.S.); Department of Neurology, Foshan Sanshui District People's Hospital, Guangdong Province, China (Y.C.); Interventional Neuroradiology, Beijing Tiantan Hospital, Beijing, China (X.H., D.S., Z.M.); Department of Neurology, St. Antonius Hospital, Nieuwegein, The Netherlands (W.J.S.); Stroke Center and Department of Neurology, The First Affiliated Hospital of the University of Science and Technology of China, Division of Life Sciences and Medicine, University of Science and Technology of China, Hefei, Anhui, China (X.L., W.H., Y.Z.); Department of Neurology, Affiliated Jinling Hospital, Medical School of Nanjing University, Nanjing, China (X.L.); Department of Neurosurgery, Xuanwu Hospital, Beijing, China (X.J.); Stroke Center Neurology Division, Hôpital Foch, Suresnes, France (B.L.); Department of Neurology, Xuanwu Hospital, Beijing, China (C.L.); Department of Medicine and Neurology, Melbourne Brain Centre at the Royal Melbourne Hospital, University of Melbourne, Parkville, Victoria, Australia (F.A., B.Y., B.C.); Department of Neurology, Helsinki University Hospital, Helsinki, Finland (D.S.); Department of Neurology, Bern University Hospital, University of Bern, Bern, Switzerland (U.F.); Department of Neurology, Basel University Hospital, University of Basel, Basel, Switzerland (U.F.); Institute of Diagnostic and Interventional Neuroradiology, University Hospital Bern, Inselspital, Bern, Switzerland (J.K.); Department of Stroke Neurology, National Hospital Organization, Osaka National Hospital, Osaka, Japan (H.Y.); Department of Neurology, Dresden Neurovascular Center, University Hospital Carl Gustav Carus, Technische Universität Dresden, Dresden, Germany (V.P.); Neuroscience Section, Department of Biotechnological and Applied Clinical Sciences, University of L'Aquila, L'Aquila AQ, Italy (S.S.); Department of Neurology, Akershus University Hospital, Lørenskog, Norway and Department of General Practice, University of Oslo, Oslo, Norway (E.S.K.); Neurology Department, Leuven University Hospital, Leuven, Belgium (J.D.); Department of Radiology, Imperial College Healthcare NHS Trust, Charing Cross Hospital, London, UK (K.L., D.R.); Interventional Neuroradiology, Koc University Hospital, Istanbul University, Istanbul, Turkey (K.A.); Neuroradiology, University Hospital 'San Giovanni di Dio e Ruggi d'Aragona', Salerno, Italy (F.D.); Department of Neurology, SUNY Upstate, Syracuse, NY (H.E.M.); Royal North Shore Hospital, Sydney, Australia (A.M.); Department of Neurology, Radiology, UT Southwestern, TX (R.N.-W.); Department of Neurology, Westchester Medical Center, NY (F.A.-M.); Department of Neurology, Affiliated Hangzhou First People's Hospital, Zhejiang University School of Medicine,

Downloaded from http://ahajournals.org by on November 29, 2022

8

Hangzhou, China (H.S.); Cerebrovascular Disease Department, 115 People Hospital, Ho Chi Minh City, Vietnam (T.H.N.); Stroke Center, Bach Mai Hospital, Hanoi Medical University, Hanoi, Vietnam (M.D.T.); Vietnam National University, Hanoi-University of Medicine and Pharmacy, Hanoi, Vietnam (M.D.T.); Radiology Department, Brest University Hospital, Brest, France (J.-C.G.); Department of Interventional Neuroradiology-NEURI Brain Vascular Center, Bicêtre Hospital, APHP, Le Kremlin Bicêtre, France (J.C.); Department of Diagnostic and Interventional Neuroradiology, Hospital Foch, Suresnes, France (A.C.); Universitätsklinikum Hamburg-Eppendorf, Klinik und Poliklinik für Interventionelle Neuroradiologie, Hamburg, Germany (L.M., J.F.); Department of Neurology, California Pacific Medical Center, CA (J.E.); Department of Neurology, Neurosurgery, Wellstar Neuroscience Institute, GA (R.G.); Department of Neurology, Neurosurgery, Barrow Neurological Institute, Phoenix, AZ (A.P.J.); Department of Neurology, Ajou University Hospital, Ajou University School of Medicine, Suwon, Korea (J.S.L.); Universitätsklinikum Hamburg-Eppendorf, Klinik und Poliklinik für Neurologie, Hamburg, Germany (G.T.); Department of Neurology, Heidelberg University Hospital, Heidelberg, Germany (S.N.); Department of Neurology, Klinikum Ludwigshafen, Ludwigshafen, Germany (S.N.); Department of Neurology, Xinqiao Hospital and The Second Affiliated Hospital, Army Medical University, Chongqing, China (Q.Y.); Neuroscience and Stroke Program, Bon Secours Mercy Health St Vincent Hospital, Toledo, OH (O.O.Z.); Department of Neuroradiology, University Hospital Basel, Basel, Switzerland; Department of Neurology, The 903rd Hospital of The People's Liberation Army, Hangzhou, China

#### ACKNOWLEDGMENTS

None.

#### **Disclosures**

Dr Alemseged reported research grants from Medical Research Future Fund, Australian Heart Foundation, Sylvia & Charles Viertel Charitable Foundation. Dr English disclosed he is cofounder and equity owner of Route 92 Medical. He also reported consultant work with Stryker Neurovascular. Dr Fischer reported research grants from Medtronic; consultant for Medtronic, Stryker, CSL Behring; advisory board for Alexion/Portola. Dr Kaesmacher reported grants from the Swiss Academy of Medical Sciences/Bangerter Foundation. Swiss Stroke Society, Clinical Trials Unit Bern, and the Swiss National Science Foundation. Dr Nagel reported consultancy for Brainomix, speaker bureaus with Boehringer Ingelheim and Pfizer. Dr Nguyen reported research support from Medtronic and SVIN. Dr Puetz reported fees as lecturer for Daiichi Sankyo. Dr Sacco reported research grants from Novartis and Uriach; fees for advisor or speaker from Abbott, Allergan-Abbvie, AstraZeneca, Lilly, Lundbeck, Novartis, Novo Nordisk, Pfizer, Teva. Dr Siegler reported consulting from Ceribell and speakers' bureau with AstraZeneca. Dr Thomalla reported fees as a consultant from Acandis, Alexion, Amarin, Bayer, Bristol Myers Squibb/Pfizer, Boehringer Ingelheim, Portola, and Stryker. Dr Yamagami reported research grants from Bristol-Myers Squibb, lecturer's fees from Bayer, Daiichi-Sankyo, Stryker, Bristol-Myers Squib; advisory boards for Daiichi-Sankyo.

#### REFERENCES

- Zeumer H, Hacke W, Ringelstein EB. Local intraarterial thrombolysis in vertebrobasilar thromboembolic disease. *AJNR Am J Neuroradiol.* 1983;4:401-404.
- Haussen DC, Al-Bayati AR, Mohammaden MH, Sheth SA, Salazar-Marioni S, Linfante I, Dabus G, Starosciak AK, Hassan AE, Tekle WG, et al. The Society of Vascular and Interventional Neurology (SVIN) Mechanical Thrombectomy Registry: methods and primary results. *Stroke: Vasc Interv Neurol.* 2022;2:e000234.
- Nguyen TN, Strbian D. Endovascular therapy for stroke due to basilar artery occlusion: a BASIC challenge at BEST. *Stroke*. 2021;52:3410-3413.
- Kong W, Yuan J, Huang J, Song J, Zhao C, Sang H, Luo W, Xie D, Gao F, Li H, et al. Outcomes of endovascular therapy in acute basilar artery occlusion with severe symptoms. *JAMA Netw Open*. 2021;4:e2139550.
- Kang D-H, Jung C, Yoon W, Kim SK, Baek BH, Kim J-T, Park MS, Kim YW, Hwang YH, Kim Y-S, et al. Endovascular thrombectomy for acute basilar artery occlusion: a multicenter retrospective observational study. *J Am Heart Assoc.* 2018;7:e009419. http://doi.org/10.1161/JAHA.118. 009419

- Writing Group for the BASILAR Group, Zi W, Qiu Z, Wu D, Li F, Liu H, Liu W, Huang W, Shi Z, Bai Y, et al. Assessment of endovascular treatment for acute basilar artery occlusion via a nationwide prospective registry. *JAMA Neurol*. 2020;77:561-573.
- Tao C, Qureshi AI, Yin Y, Li J, Li R, Xu P, Sun J, Liao G, Yue X, Shi H, et al. Endovascular treatment versus best medical management in acute basilar artery occlusion strokes: results from the ATTENTION multicenter registry. *Circulation*. 2022;101161CIRCULATIONAHA121058544.
- Meinel TR, Kaesmacher J, Chaloulos-lakovidis P, Panos L, Mordasini P, Mosimann PJ, Michel P, Hajdu S, Ribo M, Requena M, et al. Mechanical thrombectomy for basilar artery occlusion: efficacy, outcomes, and futile recanalization in comparison with the anterior circulation. *J Neurointerv Surg.* 2019;11:1174-1180.
- Langezaal LCM, van der Hoeven EJRJ, Mont'Alverne FJA, de Carvalho JJF, Lima FO, Dippel DWJ, van der Lugt A, Lo RTH, Boiten J, Lycklama À Nijeholt GJ, et al. Endovascular therapy for stroke due to basilar-artery occlusion. *N Engl J Med.* 2021;384:1910-1920.
- Liu X, Dai Q, Ye R, Zi W, Liu Y, Wang H, Zhu W, Ma M, Yin Q, Li M, et al. Endovascular treatment versus standard medical treatment for vertebrobasilar artery occlusion (BEST): an open-label, randomised controlled trial. *Lancet Neurol*. 2020;19:115-122.
- Drumm B, Banerjee S, Qureshi MM, Schonewille WJ, Klein P, Huo X, Chen Y, Strbian D, Hu W, Ji X, et al. Current opinions on optimal management of BAO: after the BEST of BASICS (ABBA) survey. *Stroke: Vasc Interv Neurol.* 2022;0:e000538.
- Huo X, Klein P, Raynald, Drumm B, Chen Y, Qureshi MM, Schonewille WJ, Liu X, Hu W, Ji X, et al. Perceptions on basilar artery occlusion management in China versus other countries: Analysis of the after the BEST of BASICS (ABBA) survey. *J Stroke Cerebrovasc*. 2022;31:106804. http://doi.org/10.1016/j.jstrokecerebrovasdis.2022.106804
- Huo X, Gao F, Sun X, Ma N, Song L, Mo D, Liu L, Wang B, Zhang X, Miao Z. Endovascular mechanical thrombectomy with the solitaire device for the treatment of acute basilar artery occlusion. *World Neurosurg*. 2016;89:301-308.
- Ma G, Sun X, Tong X, Jia B, Huo X, Luo G, Wang B, Deng Y, Gao F, Song L, et al. Safety and efficacy of direct angioplasty in acute basilar artery occlusion due to atherosclerosis. *Front Neurol.* 2021;12:651653.
- Nguyen TN, Babikian VL, Romero R, Pikula A, Kase CS, Jovin TG, Norbash AM. Intra-arterial treatment methods in acute stroke therapy. *Front Neurol.* 2011;2:9.
- Weyland CS, Neuberger U, Potreck A, Pfaff JAR, Nagel S, Schönenberger S, Bendszus M, Möhlenbruch MA. Reasons for failed mechanical thrombectomy in posterior circulation ischemic stroke patients. *Clin Neuroradiol*. 2021;31:745-752.
- Eskey CJ, Meyers PM, Nguyen TN, Ansari SA, Jayaraman M, McDougall CG, DeMarco JK, Gray WA, Hess DC, Higashida RT, et al. Indications for the performance of intracranial endovascular neurointerventional procedures: a scientific statement from the American Heart Association. *Circulation*. 2018;137:e661-e689.
- Caroff J, Aubert L, Lavenu-Bombled C, Figueiredo S, Habchi K, Cortese J, Eugene F, Ognard J, Tahon F, Forestier G, et al. Antithrombotic therapies for neurointerventional surgery: a 2021 French comprehensive national survey. J Neurointerv Surg. 2022. http://doi.org/10.1136/neurintsurg-2021-018601
- Tao C, Li R, Zhu Y, Qun S, Xu P, Wang L, Zhang C, Liu T, Song J, Sun W, et al. Endovascular treatment for acute Basilar Artery Occlusion – a multicenter randomized controlled trial (ATTENTION). *Int J Stroke.* 2022;17474930221077164.
- Li C, Wu C, Wu L, Zhao W, Chen J, Ren M, Yao C, Yan X, Dong C, Song H, et al. Basilar Artery Occlusion Chinese Endovascular Trial: protocol for a prospective randomized controlled study. *Int J Stroke*. 2021;17474930211040923.
- Edwards C, Drumm B, Siegler JE, Banerjee S, Schonewille WJ, Liu X, Klein P, Qureshi MM, Huo X, Chen Y, et al. Basilar artery occlusion management: specialist perspectives from After the BEST of BASICS (ABBA) study. Forthcoming.
- Herweh C, Abdalkader M, Nguyen TN, Puetz V, Schöne D, Kaiser D, Chen C-H, Jeng J-S, Möhlenbruch MA, Ringleb PA, et al. Mechanical thrombectomy in isolated occlusion of the proximal posterior cerebral artery. *Front Neurol.* 2021;12:697348.
- Berberich A, Finitsis S, Strambo D, Michel P, Herweh C, Meyer L, Hanning U, Strbian D, Abdalkader M, Nogueira RG, et al. Endovascular therapy versus no endovascular therapy in patients receiving best medical

management for acute isolated occlusion of the posterior cerebral artery: a systematic review and meta-analysis. *Eur J Neurol.* 2022;29:2664-2673. http://doi.org/10.1111/ene.15410

- 24. Turk AS, Siddiqui A, Fifi JT, De Leacy RA, Fiorella DJ, Gu E, Levy El, Snyder KV, Hanel RA, Aghaebrahim A, et al. Aspiration thrombectomy versus stent retriever thrombectomy as first-line approach for large vessel occlusion (COMPASS): a multicentre, randomised, open label, blinded outcome, non-inferiority trial. *Lancet*. 2019;393:998-1008.
- Lapergue B, Blanc R, Gory B, Labreuche J, Duhamel A, Marnat G, Saleme S, Costalat V, Bracard S, Desal H, et al. Effect of endovascular contact aspiration vs stent retriever on revascularization in patients with acute ischemic stroke and large vessel occlusion: the ASTER randomized clinical trial. JAMA. 2017;318:443-452.
- Lapergue B, Blanc R, Costalat V, Desal H, Saleme S, Spelle L, Marnat G, Shotar E, Eugene F, Mazighi M, et al. Effect of thrombectomy with combined contact aspiration and stent retriever vs stent retriever alone on revascularization in patients with acute ischemic stroke and large vessel occlusion: the ASTER2 randomized clinical trial. *JAMA*. 2021;326:1158-1169.
- Abdelrady M, Ognard J, Cagnazzo F, Derraz I, Lefevre P-H, Riquelme C, Gascou G, Arquizan C, Dargazanli C, Cheddad El Aouni M, et al. Frontline thrombectomy strategy and outcome in acute basilar artery occlusion. *J Neurointerv Surg.* 2022. http://doi.org/10.1136/neurintsurg-2021-018180
- Gory B, Mazighi M, Blanc R, Labreuche J, Piotin M, Turjman F, Lapergue B. Mechanical thrombectomy in basilar artery occlusion: influence of reperfusion on clinical outcome and impact of the first-line strategy (ADAPT vs stent retriever). *J Neurosurg.* 2018;129:1482-1491.
- Berndt MT, Pree D, Kaesmacher J, Maegerlein C, Friedrich B, Zimmer C, Wunderlich S, Mück FG, Wirth S, Boeckh-Behrens T. From perviousness to plaque imaging in acute basilar occlusions: the impact of underlying stenosis and how to detect it. *Stroke*. 2020;51:766-774.
- Zhang X, Luo G, Jia B, Mo D, Ma N, Gao F, Zhang J, Miao Z. Differences in characteristics and outcomes after endovascular therapy: a singlecenter analysis of patients with vertebrobasilar occlusion due to underlying intracranial atherosclerosis disease and embolism. *Interv Neuroradiol.* 2019;25:254-260.
- Lee JS, Lee S-J, Hong JM, Alverne FJAM, Lima FO, Nogueira RG. Endovascular treatment of large vessel occlusion strokes due to intracranial atherosclerotic disease. J Stroke. 2022;24:3-20.
- Yoo J, Lee S-J, Hong J-H, Kim Y-W, Hong JM, Kim C-H, Kang D-H, Choi JW, Kim Y-S, Sohn S-I, et al. Immediate effects of first-line thrombectomy devices for intracranial atherosclerosis-related occlusion: stent retriever versus contact aspiration. *BMC Neurol*. 2020;20:283.
- Lee S-J, Hong JM, Kim JS, Lee JS. Endovascular treatment for posterior circulation stroke: ways to maximize therapeutic efficacy. J Stroke. 2022;24:207-223.
- Jolly SS, James S, Džavík V, Cairns JA, Mahmoud KD, Zijlstra F, Yusuf S, Olivecrona GK, Renlund H, Gao P, et al. Thrombus aspiration in ST-segment-elevation myocardial infarction: an individual patient meta-

analysis: thrombectomy trialists collaboration. *Circulation*. 2017;135:143-152.

- Turan TN, Zaidat OO, Gronseth GS, Chimowitz MI, Culebras A, Furlan AJ, Goldstein LB, Gonzalez NR, Latorre JG, Messé SR, et al. Stroke prevention in symptomatic large artery intracranial atherosclerosis practice advisory: report of the AAN Guideline Subcommittee. *Neurology*. 2022;98:486-498.
- Turk AS, Turner R, Spiotta A, Vargas J, Holmstedt C, Ozark S, Chalela J, Turan T, Adams R, Jauch EC, et al. Comparison of endovascular treatment approaches for acute ischemic stroke: cost effectiveness, technical success, and clinical outcomes. *J Neurointerv Surg.* 2015;7:666-670.
- de Havenon A, Elhorany M, Boulouis G, Naggara O, Darcourt J, Clarençon F, Richard S, Marnat G, Bourcier R, Sibon I, et al. Thrombectomy in basilar artery occlusions: impact of number of passes and futile reperfusion. J Neurointerv Surg. 2022. http://doi.org/10.1136/neurintsurg-2022-018715
- Zaidat OO, Castonguay AC, Linfante I, Gupta R. First pass effect: a new measure for stroke thrombectomy devices. *Stroke*. 2018;49:660-666. https://www.ahajournals.org/doi/abs/10.1161/STROKEAHA.117. 020315
- Mokin M, Primiani CT, Castonguay AC, Nogueira RG, Haussen DC, English JD, Satti SR, Chen J, Farid H, Borders C, et al. First pass effect in patients treated with the Trevo stent-retriever: a TRACK registry study analysis. *Front Neurol.* 2020;11:83.
- Aubertin M, Weisenburger-Lile D, Gory B, Richard S, Blanc R, Ducroux C, Piotin M, Labreuche J, Lucas L, Dargazanli C, et al. First-pass effect in basilar artery occlusions: insights from the endovascular treatment of ischemic stroke registry. *Stroke*. 2021;52:3777-3785.
- Mohammaden MH, Haussen DC, Al-Bayati AR, Hassan A, Tekle W, Fifi J, Matsoukas S, Kuybu O, Gross BA, Lang MJ, et al. Stenting and angioplasty in neurothrombectomy: matched analysis of rescue intracranial stenting versus failed thrombectomy. *Stroke*. 2022;101161STROKEAHA121038248.
- Luo G, Gao F, Zhang X, Jia B, Huo X, Liu R, Chi MS, Ma G, Peng G, Zhang J, et al. Intracranial stenting as rescue therapy after failure of mechanical thrombectomy for basilar artery occlusion: data from the ANGEL-ACT registry. *Front Neurol.* 2021;12:739213.
- 43. Krishnan K, Nguyen TN, Appleton JP, Law ZK, Caulfied M, Cabrera C, Lenthall R, Hewson D, England T, McConachie N, et al. Antiplatelet resistance: a review of concepts, mechanisms and implications for management in acute ischaemic stroke and transient ischaemic attack. *Stroke: Vasc Interv eurol.* In press.
- Roushdy T, Aref H, Kesraoui S, Temgoua M, Nono KP, Gebrewold MA, Peter W, Gopaul U, Belahsen MF, Ben-Adji D, et al. Stroke services in Africa: what is there and what is needed. *Int J Stroke*. 2022;17474930211066416.
- Mai DT, Dao XC, Luong NK, Nguyen TK, Nguyen HT, Nguyen TN. Current state of stroke care in Vietnam. Stroke: Vasc Interv Neurol. 2022;2:e000331.